


**PATIENT PRESENTING CLINICAL SIGNS**

**PATIENT**  
 Chewy Vincente  
**SPECIES**  
 Canine  
**BREED**  
 Griffon Brussels  
**SEX**  
 MN  
**Age**  
 10 years  
**WEIGHT**  
 5.1 kg

**PRESENTING CLINICAL SIGNS**  
 History: Vomiting, diarrhea, inappetence, lethargy.  
 Physical Examination: N/A.  
 Urinalysis: N/A.  
 CBC: Mild leukocytosis.  
 Serum Biochemistry: Mildly elevated ALP activity, which has improved. Resolved elevated urea.  
 Radiographic Findings: N/A.

**ULTRASONOGRAPHIC EXAMINATION OF THE ABDOMEN**
**Urinary System**

**Age**  
 10 years

Full urinary bladder with a normal thickness and appearance of the wall. Normal anechoic urine with no sediment or uroliths evident.

**WEIGHT**  
 5.1 kg

Normal trigone area, proximal urethra, and iliac blood vessels.

Normal iliac lymph nodes. Ureters not visualized.

Normal renal size (left 3.9 cm, right 3.8 cm) with increased echogenic appearance, some loss of cortico-medullary differentiation, and normal pelvis and capsule.

**INTERPRETED BY**

Remo Lobetti, BVSc,  
 MMedVet (Med), PhD, Dipl.  
 ECVIM

**Reproductive System**

N/A.

**IMAGING PERFORMED BY**

Dr Stan Gira

**Adrenal Glands**

Normal shape, echogenic appearance, and position. Normal size of the left gland (0.53 cm), plump right gland (0.8 cm).

**HOSPITAL NAME**

Sabadilla Animal Clinic

**Spleen**

Normal size and echogenic appearance. Smooth homogenous parenchyma, regular curvilinear capsule, and normal vasculature. No evidence of inflammatory, neoplastic, infarction, or infiltrative changes noted.

**REFERRING VET**

Dr Louise Corbeil

**Liver**
**INVOICE**

304047

Normal size, echogenic appearance, portal markings, and regular curvilinear capsule. No nodules or masses evident.

**Gall bladder**
**DATE**

3/27/23

Full containing normal anechoic bile. Normal thickness and appearance of the wall. Normal bile duct.

**PATIENT*****Gastrointestinal***

Chewy Vincente

Normal appearance of the stomach, duodenum, small intestine, ileo-cecal junction, and colon with no loss of layering, normal wall thickness and peristaltic activity, and no distension of the lumen.

**SPECIES*****Pancreas***

Canine

Normal size and echogenic appearance. Regular capsule. Normal echogenic appearance of the mesentery and fat surrounding the pancreas.

**BREED*****Free Abdomen***

Griffon Brussels

Normal mesenteric lymph nodes.

**SEX**

No ascites evident.

**MN**

Normal size of the caudal vena cava, portal vein, and aorta with no obvious turbulent blood flow evident.

**Age****ULTRASONOGRAPHIC FINDINGS**

10 years

Primary Findings:

**WEIGHT**

- Right adenomegaly?

5.1 kg

Secondary Findings:

- Age-related renal changes.

**INTERPRETED BY**

Remo Lobetti, BVSc,  
MMedVet (Med), PhD, Dipl.  
ECVIM

**INTERPRETATION OF THE FINDINGS & FURTHER RECOMMENDATIONS**

In essence a normal ultrasound examination of the abdomen with no obvious etiology for the presenting clinical signs.

**IMAGING PERFORMED BY**

Dr Stan Gira

The right adenomegaly is most likely an incidental finding but should be monitored for development of Cushing's disease.

**HOSPITAL NAME**

Sabadilla Animal Clinic

Further assessment that could be considered would be fecal analysis and cPL/PSL assay.

**REFERRING VET**

Dr Louise Corbeil

**INVOICE**

304047

**DATE**

3/27/23



**PATIENT**

Chewy Vincente

**SPECIES**

Canine

**BREED**

Griffon Brussels

**SEX**

MN

**Age**

10 years

**WEIGHT**

5.1 kg

**INTERPRETED BY**

Remo Lobetti, BVSc,  
 MMedVet (Med), PhD, Dipl.  
 ECVIM

**IMAGING PERFORMED BY**

Dr Stan Gira

**HOSPITAL NAME**

Sabadilla Animal Clinic

**REFERRING VET**

Dr Louise Corbeil

**INVOICE**

304047

**DATE**

3/27/23

**IMAGES**

**Right adrenal**



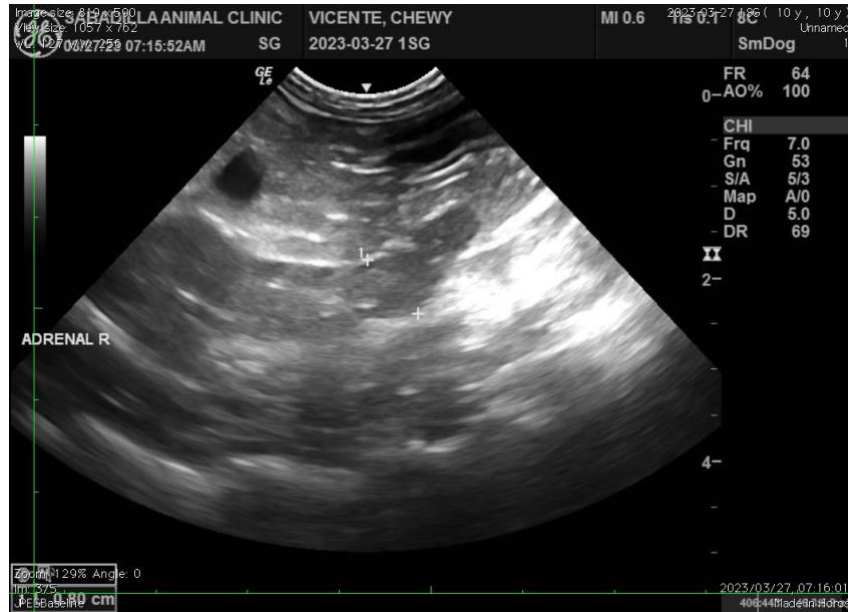

The information and recommendations provided are based on the images presented by the referring veterinarian. No evaluation can be communicated regarding pathology that was not visible in the image/video clips provided.

Thank you for this referral. If the clinical or image interpretation does not parallel your findings or if I can be of any further assistance, please contact me.

**Remo Lobetti, BVSc, MMedVet (Med), PhD, Dipl. ECVIM (Internal Medicine)**  
[rlobetti@mweb.co.za](mailto:rlobetti@mweb.co.za)